

Research Journal of Pharmaceutical, Biological and Chemical Sciences

Ameliorative Effect of Carvedilol and N-acetylcysteine on Doxorubicininduced Cardiotoxicity in Rats, Possible Role of SIRT 1.

Hanan T. Emam*, and Amany N. Ibrahim.

Clinical Pharmacology Department; Faculty of Medicine, Benha University, Egypt.

ABSTRACT

Doxorubicin (DOX) is one of the most potent antitumor agents, but its use is limited by development of cardiotoxicity involving cardiomyocyte apoptosis and myocardial fibrosis. This study was aimed to evaluate the cardio- protective effects of carvedilol and N-acetylcysteine alone and in combination on doxorubicininduced cardiotoxicity in rats. Male albino rats were classified into 7 equal groups; 1st group which is normal control group, 2nd and 3rd group involve normal rats receive carvedilol (10 mg/kg/day) and N-acetylcysteine (200 mg/kg/day) respectively. Cardiotoxicity was induced by I.P injection of 6 equal doses of doxorubicin (2.5 mg/kg) within two weeks. Cardio-toxic rats were divided into 4 groups; DOX untreated group, carvedilol treated group, N-acetylcysteine treated group and (carvedilol + N-acetylcysteine) treated group. The drugs were given for 14 day concomitantly with I.P doxorubicin administration. The current work revealed that treatment with either carvedilol or/and N-acetylcysteine resulted in a significant improvement of doxorubicininduced cardiotoxicity; evident by a significant reduction of heart rate, ST segment elevation, serum creatinine phosphokinase (CPK-MB), troponin-I activity, serum interluken-6 (IL-6),cardiac malondialdehyde (MDA), significant elevation of reduced glutathione (GSH) and serum SIRT 1 gene expression . Both drugs showed significant improvement of electrophysiological and biochemical parameters which were confirmed with histopathological examination with more significant effect of combination therapy over the effect of each drug alone.

Keywords: Doxorubicin, Cardiotoxicity, Carvedilol, N-Acetylcysteine, SIRT 1.

https://doi.org/10.33887/rjpbcs/2020.11.2.14

*Corresponding author



INTRODUCTON

Doxorubicin (DOX), an anthracycline widely used chemotherapeutic, is one of the most potent antitumor agent, but its used is limited by development of cardiomyopathy involving cardiomyocytes apoptosis and myocardial fibrosis that may lead to congestive heart failure usually refractory to common medications [1]

Cardiomyopathy is the most severe form of chronic doxorubicin cardiotoxicity; its incidence is nearly 30% at cumulative doses [2].

Although doxorubicin- induced cardiotoxicity is dose dependent, some patients may develop cardiotoxicity at relatively low doses and some may receive high doses without developing cardiomyopathy [3].

Factors that enhance developing of cardiotoxicity at low doses include prior mediastinal or pericardial irritation, pre-existing heart disease, concomitant use of other cardio-toxic medications [4].

If the cardiac complication resulting from doxorubicin could be prevented or at least reduced, higher doses could be used and so increasing cancer cure rates can be reached **[5]**.

Silent information regulator 1 (SIRT1) is a nicotinamide adenine dinucleotide (NAD+)-dependent class III histone deacetylase, which play an important role in regulation of several factors responsible for cellular defense mechanisms against oxidative stress and inflammation [6]

Carvedilol (CAR) is non selective beta blocker with α 1-blocking activity decreasing heart rate, decreasing contractility, vasodilator and has antioxidant effect, Carvedilol has used in the treatment of congestive heart failure, hypertension, and also myocardial infarction[7].

N-Acetylcysteine (NAC) is a thiol-containing antioxidant. Its antioxidant action originates from its ability to stimulate glutathione (GSH) synthesis and scavenging reactive oxygen species (ROS), NAC has used as a chelator of some heavy metals such as chromium to protect against oxidative stress[8]. NAC has been investigated for use as an antioxidant in treating an array of diseases including lived failure [9].

The aim of the present study was to evaluate the possible protective effect of carvedilol and Nacetylcysteine alone and in combination on doxorubicin-induced cardiotoxicity in rats and the possible mechanisms underlying this action.

MATERIAL AND METHODS

Animals

Adult male albino rats (n=70), each 150-200 g. at the beginning of the study. They were purchased from Faculty of Veterinary medicine, Benha University, Egypt. All animals were acclimatized for one week in controlled laboratory condition at 20 -25°C in a 12h light\dark cycle and had free access to standard diet and water. The study was approved by the ethical committee of Benha faculty of medicine, Benha University who adopts the guidelines for ethical conduct in the care and use of laboratory animals provided by National Research Center, Cairo, Egypt.

Drugs

Carvedilol (powder), N-Acetylcysteine (powder), other chemicals and reagents (Sigma- Aldich co., Cairo. Egypt.)

Experimental design

After acclimatization for one week, rats divided into 7 experimental groups, 10 rats each. **Group (1)**: Normal control group was fed with standard chow diet with no medication. **Group (2)**: Normal Carvedilol treated group (CAR): normal rats of this group received carvedilol 10 mg/kg/day for 14 days orally. **Group (3)**:

March - April

RJPBCS



Normal N-acetylcysteine group (CAR), normal rats of this group received N-acetylcysteine 200 mg/kg/day for 14 days orally. The previous 3 groups received I.P injection of 6 equal doses of 2.5 ml/kg normal saline within two weeks at the same time of doxorubicin administration. **Group (4)**: Doxorubicin untreated group (DOX), rats of this group received cumulative dose 15 mg/kg of doxorubicin through I.P injection of 6 equal doses of doxorubicin (2.5 mg/kg) within two weeks **[10]**. **Group (5)**: DOX+CAR treated group, rats of this group received doxorubicin as group 4 with oral administration of carvedilol 10 mg/kg/day **[11]** (from the initial day of doxorubicin as group 4 with I.P administration of N-acetylcysteine 200 mg/kg/day **[12]** from the initial day of doxorubicin injection and for 14 days. **Group (7)**: DOX+ CAR+NAC treated group, rats of this group received doxorubicin as group 4 with oral administration of carvedilol 10 mg/kg/day **[12]** from the initial day of doxorubicin as group 4 with oral administration of carvedilol 10 mg/kg/day **[12]** from the initial day of doxorubicin injection and for 14 days. **Group (7)**: DOX+ CAR+NAC treated group, rats of this group received doxorubicin as group 4 with oral administration of carvedilol 10 mg/kg/day **[12]** from the initial day of doxorubicin as group 4 with oral administration of carvedilol 10 mg/kg/day and N-acetylcysteine 200 mg/kg/day from the initial day of doxorubicin injection and for 14 days.

At the end of the experiment, twenty four hours after last dose of doxorubicin, overnight fasted rats were anaesthetized by inhalation of ether and blood samples were collected from rat tail and processed for biochemical investigation. Then rats were sacrificed and heart of each rat was dissected immediately, washed with ice cold saline and divided into 2 parts. The first one was immediately frozen at -80°C and used for biochemical analysis of tissue MDA and GSH, this portion latterly was minced and homogenized .The crude homogenate was centrifuged at 7.700 for 30 minutes and the resultant supernatant was used for assay of hepatic MDA and GSH[13]. The second part preserved in 4% formalin for histopathological and immune-histochemical examination.

Parameters measured

Electrophysiological parameter: Determination of

a- ST segment changes.

b- Heart rate (HR) by ECG.

Biochemical measurements

- Serum creatinine phosphokinase (CPK-MB) level [14]
- Troponin-I activity [15].
- Serum Interluken-6 (IL-6) [16].

Evaluation of cardiac malondialdehyde (MDA) level: [13].

Evaluation of cardiac reduced glutathione (GSH) level: [13].

Histopathologial examination

After functional studies were completed, the heart was excised as a whole, put on cold (8° C) 30 mM KCl to achieve diastolic arrest. Both atria were excised; the ventricles were preserved in neutral formalin 10% and referred for histopathological examination. The hearts were cut into transverse sections from the ventricle and interventricular septum, each section was fixed with methanol and ethanol (1:1), processed with paraffin wax, sectioned at 5μ m and stained with hematoxylin and eosin. The cardiac sections were examined under light microscopy for the presence of myocyte degenerative changes^[17].

Immuno-histochemical examination

Hearts were fixed in formalin.and then put in paraffin according to the usual histological technique. Immunohistochemistry was used to determine the caspase-3 antigen. Samples were deparaffinized and rehydrated. Caspase-3 antibodies (Thermo Fisher Scientific, USA) were stored at 4°C overnight. The suitable horseradish peroxidase conjugated secondary antibodies were added and the samples were kept for 60 min at normal room temperature. Hematoxylin Myer was used as counter stain; the sections were examined by using light microscope.



RT- qPCR [18]

RNA was extracted from blood by using RNA Mini Kit (Qiagen, USA) .Sirt1, forward TGGACGAGCTG ACCCTTGA and reverse TCCTGCGGATGTGGAGATT [18].

Statistical analysis

The results were experienced as mean ± standard deviation of the mean (S.D). The overall significance was measured by One Way Analysis of Variance (ANOVA). The significance between individual groups was detected by t test. P value less than 0.05% was considered significant^[19].

RESULTS

Heart rate (HR) and ST segment elevation changes

CAR and NAC treated normal rats showed non-significant effect on HR and ST segment elevation (p > 0.05) compared to control group. In DOX non-treated group there was statistically significant increase (p<0.05) in HR and ST segment elevation compared to control group. Treatment of DOX groups with CAR or/and NAC resulted in significant decrease (p<0.05) in HR and ST segment elevation compared to DOX non-treated group with more significant effect of combination therapy (p<0.05) if compared to each drug alone (Table 1) (Fig. 1&2).

Parameters Groups	Heart rate (beat/min)	ST segment elevation (mm)
Normal control group	270.4 ± 8.5	0
Normal CAR treated group	272.6±9.2	0
Normal NAC treated group	274.5± 8.9	0
DOX untreated group	390.8 ± 35.4ª	2.84 ± 0.32 ^a
DOX+ CAR treated group	314.8 ± 31 ^{a,b}	1.78 ± 0.23 ^{a,b}
DOX+ NAC treated group.	350,7 ± 30 ^{a,b,c}	2.32 ± 0.24 ^{a,b}
DOX+ CAR+NAC treated group	280.8 ± 25	a,b,c,d 1.05 ±0.18

Table (1): HR and ST segment elevation in different studied groups (Mean ± SD):

a: Significant difference versus Normal control group at p<0.05.

b: Significant difference versus DOX untreated group at p<0.05.

c: Significant difference versus DOX+CAR treated group at p<0.05.

d: Significant difference versus DOX+ NAC treated group at p<0.05.

Serum levels of CPK-MB, Troponin-I and IL-6

CAR and NAC treated normal rats showed non-significant effect on serum levels of CPK-MB, Troponin-I and IL-6 (p > 0.05) compared to control group. In DOX untreated group there was statistically significant increase (p<0.05) in these parameters compared to control group. Treatment of DOX g r o u p s with C A R or/and NAC resulted in significant improvement (p<0.05) in CPK-MB, Troponin-I and IL-6 serum levels compared to DOX non-treated group but it was still at significant higher level (p<0.05) if compared to control group with more significant effect of combination therapy (p<0.05) if compared to each drug alone (Table 2) (Fig. 3, 4 & 5).



СК-МВ Troponin-I (ng/ml) Serum (IL-6) Parameters Groups (ng/ml) nmol/L Normal control group 5.4±0.23 0.37±0.03 0.224±0.021 5.37±0.25 0.38±0.03 0.232±0.025 Normal CAR treated group Normal NAC treated group 5.42±0.31 0.37±0.02 0.226±0.023 96.56±7.2ª DOX untreated group 3.53±0.28^a 1.38±0.12^a $48.4 \pm 4.8^{a,b}$ 1.43±0.09^{a,b} 0.872±0.06^{a,b} **DOX+ CAR treated group** $67.8 \pm 6.2^{a,b,c}$ 0.735±0.07^{a,b} DOX+ NAC treated group. 2.34±0.18 DOX +CAR+NAC treated group 24.5±2.2^{a,b,c,d} 0.74±0.05^{a,b,c,d} 0.423±0.029^{a.b,c,d} ↓55.3% ↓77.8%

Table (2): Serum CK-MB& serum Troponin-I and IL6 in different studied groups (Mean ± SD)

a: Significant difference versus Normal control group at p<0.05.

b: Significant difference versus DOX untreated group at p<0.05.

c: Significant difference versus DOX+CAR treated group at p<0.05.

d: Significant difference versus DOX+ NAC treated group at p<0.05.

Cardiac Levels of (MDA) & (GSH) serum SIRT 1 expression in different studied groups

CAR and NAC treated normal rats showed non-significant effect on cardiac MDA &GSH levels and serum SIRT 1 expression. MDA was significantly (p<0.05) increased with significant (p<0.05) decrease of GSH and SIRT 1 expression in DOX u n treated group compared to control group, their levels significantly (p<0.05) improved in DOX+ CAR and DOX+ NAC treated groups, both groups showed insignificant difference between them, with more significant effect of combination therapy (p<0.05) if compared to each drug alone (Table 3) (Fig.6 & 7& 8).

Table (3): Cardiac levels of (MDA) & (GSH) and serum SIRT 1 expression in different studied groups (Mean ±SD).

Groups	Cardiac (MDA) nmol/g	Cardiac (GSH) nmol/g	Serum SIRT 1 expression
Normal control group	35.2 ± 2.6	0.282 ± 0.02	4.36±0.24
Normal CAR treated group	34.6 ± 2.4	$\textbf{0.278} \pm \textbf{0.019}$	4.40±0.26
Normal NAC treated group	34.4 ± 2.3	$\textbf{0.291} \pm \textbf{0.021}$	4.42±0.27
DOX untreated group	96.7 ± 8.2ª	0.089 ± 0.005 ^a	0.82±0.05 ª
DOX+ CAR treated group	60.58 ± 4.7 ^{a,b}	0.178 ± 0.013 ^{a,b}	3.18±0.22 ^{a,b}
DOX+ NAC treated group	58.3 ± 4.2 ^{a,b}	0.182 ± 0.016 ^{a,b}	3.12±0.21 ^{a,b}
DOX+ CAR+ NAC treated group	40.5 ± 3.8 ^{b,c,d}	0.252 ± 0.023 ^{b,c,d}	3.96±0.23 ^{b,c,d}

a: Significant difference versus Normal control group at p<0.05.

b: Significant difference versus DOX untreated group at p<0.05.

c: Significant difference versus DOX+CAR treated group at p<0.05.

d: Significant difference versus DOX+ NAC treated group at p<0.05.



Histopathological examination

Histopathological examination of the heart for detection of signs of acute ischemia and inflammation was done at the end of the experiment in different groups:

Group (1) control normal group: showed normal cardiac muscle (Fig.8).with central elongated nuclei, eosinophilic cytoplasm and striations **Group (2)** Normal CAR treated group: showed normal cardiac muscle (Fig.9).**Group (3)** Normal NAC treated group: showed normal cardiac muscle (Fig. 10).**Group (4)** DOX untreated group: showing (A) Disarrangement of myocardial fibers with cytoplasmic vacuoles (B) cellular infiltration (C) Interstitial edema (Fig.11).**Group (5)** DOX+ CAR treated group: showing (A) Moderate Disarrangement of myocardial fibers with no cytoplasmic vacuoles (B) congested blood vessel. (C) Interstitial edema (Fig.12).**Group (6)** DOX+ NAC treated group: showing (A) moderate cardiac muscle necrosis (B) congested blood vessel. (Fig.13).**Group (7)** DOX+ CAR+ NAC treated group: showing normal myocardium, mild congested blood vessel (Fig.14).

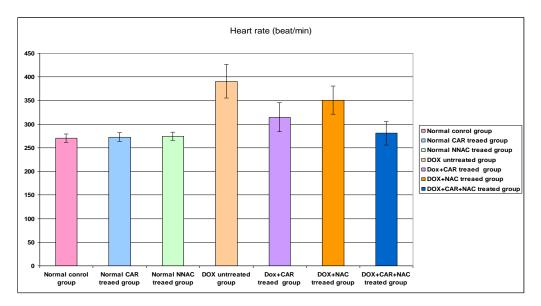

Fig.(1): Heart rate in different studied groups.

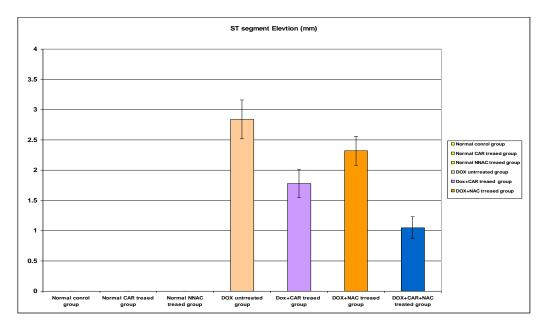

Fig. (2) ST segment elevation in different studied groups





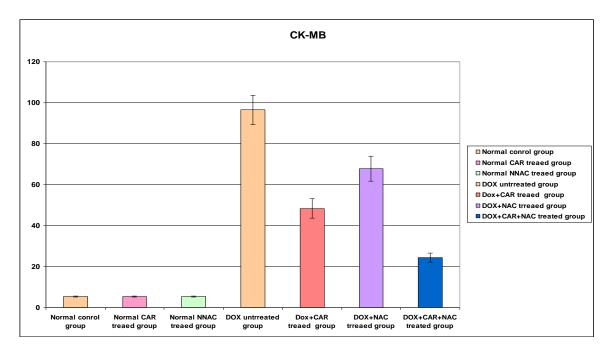

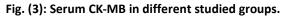

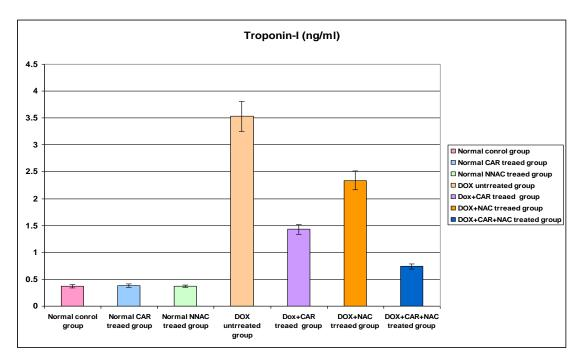

Fig. (4): Serum Troponin-I in different studied groups



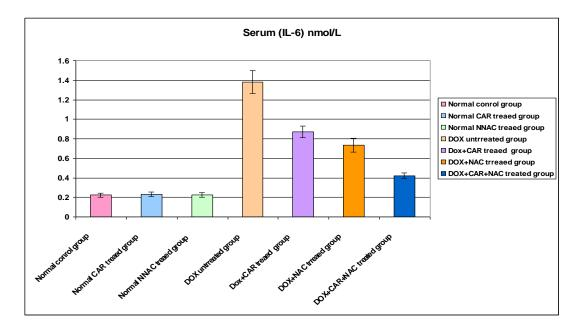

Fig. (5): Serum IL6 in different studied groups

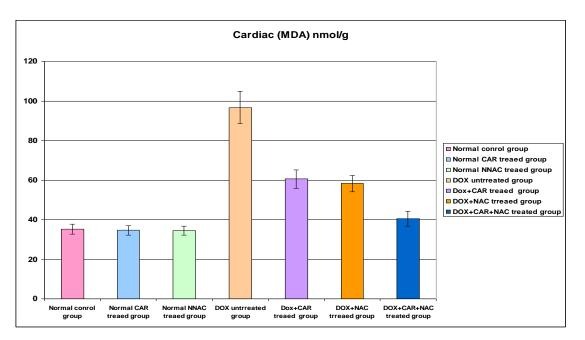

Fig. (6): Cardiac levels of (MDA) in different studied groups



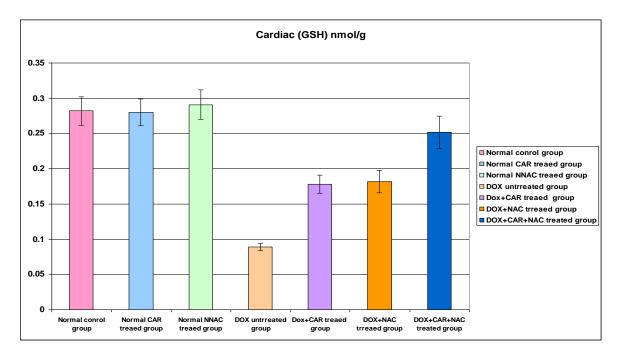

Fig. (7): Cardiac levels of (GSH) in different studied groups

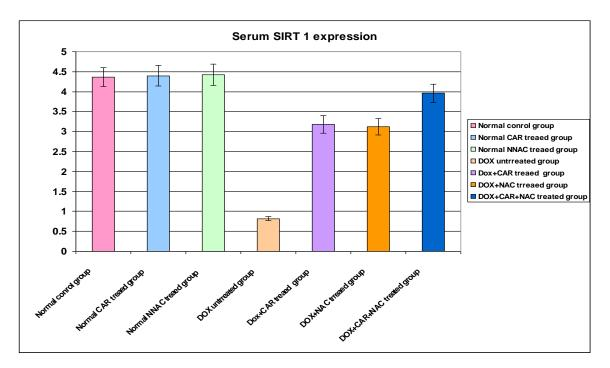

Fig. (8): Serum SIRT 1 expression in different studied groups (Mean ± SD).



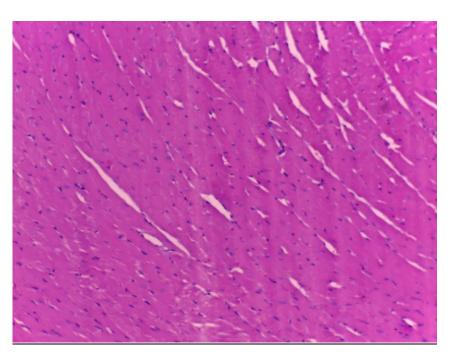

Fig. (9): Histopathology of normal control group (H & E x 200).

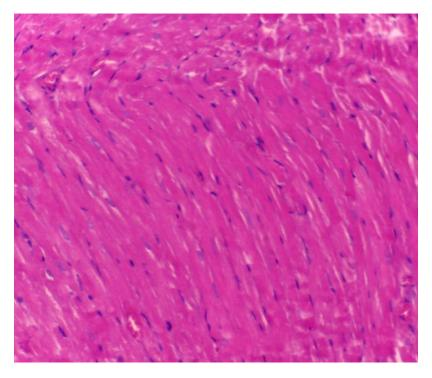

Fig. (10) Histopathology of normal CAR treated group: showed normal cardiac muscle

(H & E x 200).



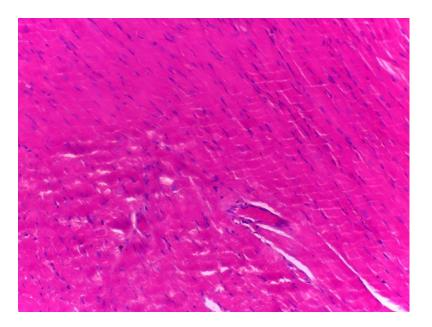

Fig. (11): Histopathology of **normal NAC treated group**: showed normal cardiac muscle (H & E x 200).

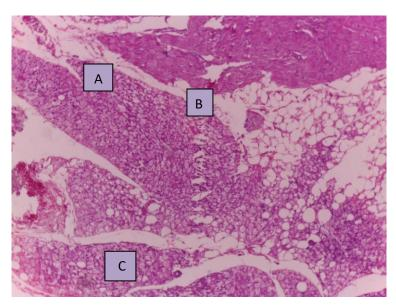

Fig. (12): Histopathology of DOX untreated rats (group 4) showing (A) Disarrangement of myocardial fibers with cytoplasmic vacuoles (B) cellular infiltration (C) Interstitial edema (H&Ex200).



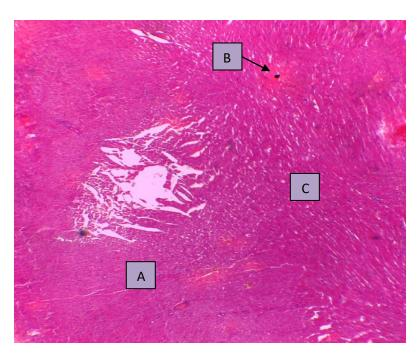

Fig. (13): Histopathology of DOX+ CAR treated rat (group 5) showing (A) Moderate Disarrangement of myocardial fibers with no cytoplasmic vacuoles (B) congested blood vessel. (C) Interstitial edema (H&Ex100).

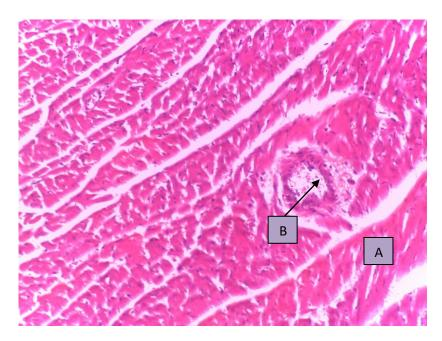

Fig. (14): Histopathology of DOX+ NAC treated rat (group 6) showing (A) moderate cardiac muscle necrosis.(B) congested blood vessel. (H&Ex200).

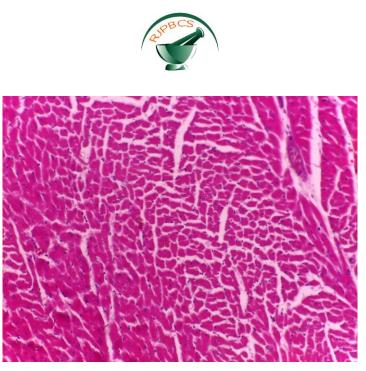

Fig. (15): Histopathology of DOX+ CAR+ NAC treated rat (group 7) showing normal myocardium, no hemorrhage and no vacuolated fibers (H & E x 200).

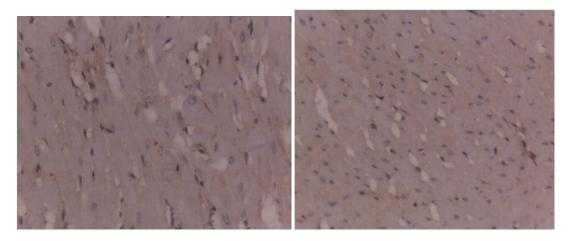

Fig. (16): A photomicrograph of normal control rats(group 1) showing minimal expression of caspase 3.

Fig. (17): A photomicrograph of normal CAR treated rats(group 2) showing minimal expression of caspase 3.

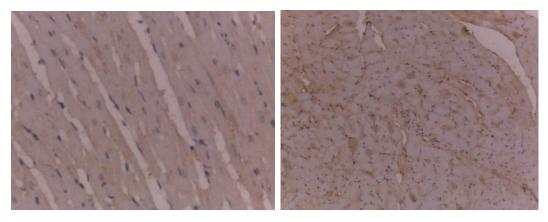

Fig. (18): A photomicrograph of normal NAC treated rats (group 3) showing minimal expression of caspase 3.

Fig. (19): A photomicrograph of DOX untreated rat (group 4) showing marked expression of caspase 3.



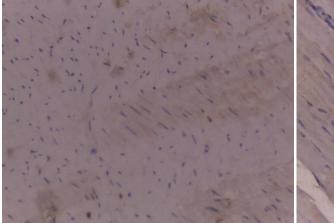

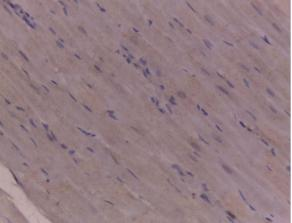

Fig. (20): A photomicrograph of DOX+ NAC treated rats(group 5) showing moderate expression of caspase 3.

Fig. (21): A photomicrograph of DOX+ NAC treated rats(group 6) showing moderate expression of caspase 3.

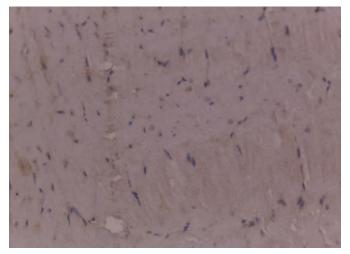

Fig. (22): A photomicrograph of DOX+ CAR+ NAC treated rats (group 7) showing minimal expression of caspase 3

DISCUSSION

Doxorubicin is one of the most widely used cytotoxic drugs for the treatment of a variety of cancers including leukemia, lymphomas and solid tumors ^[1]. The usage of doxorubicin is limited by development of cardiomyopathy involving cardiomyocyte apoptosis and myocardial fibrosis that may lead to congestive heart failure usually refractory to common medications ^[20].

Many previous studies demonstrated that the cardiopretective effect of SIRT1 through suppression of NF-KB and regulation of p53 signal responsible for cardiomyocyte inflammatory responses and apoptosis ^[21&22]. In addition, SIRT1 up regulate the activity of antioxidants such as superoxide dismutase (SOD) and catalase suggesting that overexpression of SIRT1 associated with increase cell defenses and promote the cell survival in response to Dox-induced cardiotoxicity^[23].

Silent information regulator 1 (Sirt1), a NAD+-dependent class III histone deacetylase, has the ability to deacetylate important metabolic players such as peroxisome coactivator 1 alpha, which is a key regulator of oxidative metabolism responsible for oxidative stress protection systems including manganese superoxide dismutase and catalase^[21].

March - April



Sirt1 can increase survival rate and cell resistance from stress to protect against Dox-induced oxidative damage and cell death. Overexpression of Sirt1-through up-regulating the antioxidants actions- can protect the heart from oxidative stress ^[21&23].

Furthermore, previous studies have demonstrated that Sirt1 can suppress NF-κB and adjust P53 signal, responsible for regulation of inflammation and apoptosis^[22&23].

So, Sirt1 plays critical roles in regulating inflammation, oxidative stress, and apoptosis.

This work was designed to evaluate the possible protective effect of carvedilol and N-acetylcysteine alone and in combination on doxorubicin-induced cardiotoxicity in rats and the possible mechanisms underlying this action.

The obtained data in the present work revealed that I.P injection of a cumulative dose 15 mg/kg of doxorubicin through 6 equal doses (2.5 mg/kg) within two weeks resulted in significant alteration in heart rate, ST segment elevation, serum creatinine phosphokinase (CPK-MB), troponin-I activity, serum interluken-6 (IL-6), cardiac MDA & GSH and SIRT 1 expression.

These data are in agreement with, **[24] Maryam et al., (2010)** who demonstrated ST segment elevation in doxorubicin treated rats.

These ECG changes could be explained by **[25]** who reported that ECG changes may be due to disturbance of calcium movement across the cell membrane or may be due to loss of cell membrane integrity as reported by **[26]**.

Also these results are in agreement with [27] (Rashikh et al., (2011) who detected elevations in creatinine phosphokinase and Troponin-I activity in rats after a cumulative dose of doxorubicin.

These elevations in cardiac enzymes could be explained by **[28]Hadi et al., (2012)** who determined that the myocardium contain a lot of diagnostics marker enzymes in rats for myocardial infarction which released as metabolic damage occurred, Hence, the serum levels of these marker enzymes reflect the membrane disturbance in integrity and permeability.

Our results also, in agreement with **[26] Zhou et al., (2008**) who demonstrated elevation in lipid peroxidation and decrease in GSH in doxorubicin induced cardio-toxic rats.

The present study revealed significant histopathological changes in the form of degeneration, vacuolization, inflammation and interstitial hemorrhage in doxorubicin treated rats which confirm the cardio-toxic effect of doxorubicin, these finding were in agreement with [29](Shao et al., 2007).

Several mechanisms were involved in doxorubicin induced cardiotoxicity including mitochondrial damage that may cause respiratory chain defects which allow production of free radicals and release of cytochrome c lead to induction of apoptosis **[21].** In addition, doxorubicin may produce changes in vascular endothelium-derived vasoactive mediators (endothelin-1 and cardiac nitric oxide) **[30].**

Also cellular damage may be due to increase intracellular iron accumulation producing free radicals that immediately cleaving DNA preventing its repair and replication **[24]**. Also, doxorubicin alters cardiac specific gene expression including structural, metabolic and enzyme activities **[31]** and doxorubicin activates mitogen-activated protein kinases, p38 and JNK.

The data of the present work showed that, administration of carvedilol 10 mg /kg / day orally as monotherapy concomitantly with doxorubicin injection and for 14 days resulted in significant reduction of heart rate, ST segment elevation, serum CPK-MB level, serum troponin-1, serum IL-6 level and cardiac MDA with significant elevation cardiac of GSH and SIRT 1 expression compared to doxorubicin cardio-toxic non treated rats.

These results were in agreement with [32] Spallarossa et al., (2004) and [33] Oliveira et al., (2004)

March – April



who suggested that carvedilol is potentially protective against doxorubicin cardiotoxicity by decreasing free radical release and apoptosis in cardiomyocytes.

Mousa et al., (2018) [34] reported that carvedilol markedly improves malondialdehyde, superoxide dismutase, insulin-like growth factor, vascular endothelial growth factor levels and histological and immunohistochemical structure of cardiac muscle and improve cardiac function in doxorubicininduced cardiotoxicity in rats.

Cardio-protective effect of carvedilol in this study can be explained by **[33]Oliveira et al., (2004)** who concluded that the cardiopretective effects of "carvedilol against DOX-induced mitochondrial cardiotoxicity are due to its inherent antioxidant activity and not due to its beta-adrenergic receptor blocking effect as oxidative stress, mitochondrial dysfunction, and histopathological lesions in the cardiac tissue induced by DOX , all of which are inhibited by carvedilol and not by atenolol which is other beta-adrenergic receptor antagonist lacking antioxidant properties".

Also **Mousa et al., (2018) [34]** suggested possible role of insulin-like growth factor-1 as a mechanism of cardiopretective effect of carvedilol in doxorubicin- induced cardiotoxicity.

In addition **Zhang et al., (2019) [35]**mentioned that carvedilol has protective effect against doxorubicin cardiotoxicity by augmenting the expression and activities of the anti-oxidative enzymes as well as suppress the inflammatory response, proved by the reduction of pro-inflammatory cytokines (COX2, TNF- α , IL-6, IL-1 β and IL-18), which was associated with the inactivation of nuclear factor kB. Also CAR attenuates DOX-induced apoptosis and autophagy through down-regulating cleaved caspase-3.

The present study showed that The data of the present work showed that, administration of NAC 200 mg /kg / day orally as monotherapy concomitantly with doxorubicin injection and for 14 days resulted in significant reduction of heart rate, ST segment elevation, serum CPK-MB level, serum troponin-1, serum IL-6 level and cardiac MDA with significant elevation cardiac of GSH compared to doxorubicin cardiotoxic non treated rats.. These data are supported by previous **Arica et al.**, **(2013)[12]** studies which revealed that NAC improve myocardial functions and improve histopathological picture of the heart in rats exposed to DOX-induced cardiotoxicity as it improve biochemical parameters(thiobarbituric acid reactive substance TBARS, lactate dehydrogenase , aspartate transaminase, nitric oxide NO and creatine kinase levels) as well as it preserve general architecture .

Also our results were in agreement with **[21]Wang (2012**) who reported that pretreatment with (NAC) attenuated intracellular ROS accumulation, cytotoxicity in DOX-induced cardiotoxicity.

These results can be explained **[36]Goyal et al., (2016)** who demonstrated that NAC improved the DOX- induced cardiotoxicity in a murine model of chemotherapy-induced cardiac dysfunction by decreasing oxidative stress and apoptosis.

Also **[37] Yoshida (2009)** reported that NAC attenuated doxorubicin induced oxidative stress, DNA damage, ATM activation, and p53 induction in cultured cardiac myocytes.

Many previous studies suggested the anti-oxidant effect as a cardiopretective mechanism of NAC, **[38] Mansour et al., (2015)** revealed that NAC attenuates cyclophosphamide-induced cardiotoxicity in rats by inhibiting oxidative stress and improving the antioxidant enzymes activity.

(Zhao et, al.2018) [39] demonstrated that antioxidant N-acetylcysteine (NAC) attenuated SIRT1 repression increased SIRT1 expression and decreased SIRT1 protein breakdown in antimony treated cells.

(Yang et, al. 2018) [40] suggested that NAC exerted a protective effect against PM2.5-induced respiratory oxidative stress by regulating the SIRT1 expression .

Several previous studies demonstrated the beneficial cardio-protective effect of combination therapy between CAR and other statins **as** rosuvastatin **[11)** and carnosic acid (CAA) **[35]**, but -up to our knowledge – no study demonstrate the combination between CAR and NAC.

2020

RJPBCS

11(2) Page No. 131

March – April



According to the present study, co-administration of CAR + NAC concomitantly with doxorubicin injection and for 14 days resulted in significant reduction of heart rate, ST segment elevation, serum CPK-MB level, serum troponin-1, serum IL-6 level and cardiac MDA with significant elevation cardiac of GSH compared to doxorubicin cardio-toxic non treated rats and compared to monotherapy with either each drug alone, these results were confirmed with histopathological examination, this greater cardio-protective effect may be due to synergistic effects of both drugs.

In conclusion, these findings suggest that Carvedilol and N-acetylcysteine may have cardioprotective effect mainly by their antioxidant mechanism which could be mediated through upregulating the expression of SIRT1 providing a good combination to ameliorate doxorubicin-induced cardiotoxicity.

ACKNOWLEDGMENT

Deep gratitude and appreciation to Faculty of Medicine, Benha University for great help and valuable constructive cooperation in this work.

REFERENCES

- [1] *Minotti G, Menna P, Salvatorelli E, Cario G, and Gianni L. (2004):* Anthracyclines: molecular advances and pharmacologic developments in antitumor activity and cardiotoxicity, Pharmacological Review; 56 (2): 185 229.
- [2] *Jensen BV. (2006):* Cardiotoxic consequences of anthracycline-containingtherapy in patients with breast cancer. Semin Oncol. 2006; 33 (3 Suppl 8): S15 S21.
- [3] Mouridsen HT, Langer SW and Buter J. (2007): Treatment of anthracycline extravasation with Savene(R) dexrazoxane): Results from two prospective clinical multicentre studies. Annals of Oncology; 18: 546 – 550.
- [4] Psotová J, Chlop2íková 7, Grambal F, Simánek V, and Ulrichová J. (2002):Influence of silymarin and is flavonolignans on doxorubicin-iron induced lipid peroxidation in rat heart microsomes and mitochondria in comparison with querctin. Phyother Res 16: S 63 – 67.
- [5] Tatlidede E, Sehirli Ö, Velioğlu- Öğünç A, Çetinel S, Yeğen B Ç, Yarat A, Süleymanoğlu S. And Şener G. (2009): Resveratrol treatment protects against doxorubicin-induced cardiotoxicity by alleviating oxidative damage. Free radical research, 43 (3), pp. 195 – 205.
- [6] Wang Y. Molecular links between caloric restriction and Sir2/SIRT1 Activation. Diabetes Metab J. 2014;38:321–329. doi: 10.4093/dmj.2014.38.5.321.
- [7] Chen and Chow M.S. (1997): Focus on carvedilol: a novel beta-adrenergic blocking agent for the treatment of congestive heart failure. Formulary 32(8): 795-805.
- [8] Yedjou CG and Tchounwou PB. (2007): N-aceyl-1-cysteine affords protection against lead-induced cytotoxicity and oxidative stress in human liver carcinoma (HepG2) cells. In. J. Environ. Res. Pub. Health, 4 (2): 132 – 137.
- [9] Morsy MA, Abdalla AM, Mahmoud AM. et al., (2012): Protective effects of curcumin, alpha-lipoic acid, and N-acetylcysteine against car bon tetracloride-induced liver fibrosis in rats, J. Physol. Biochem., 68 (1): 29 – 35.
- Krishnamurthy B, Rani N, Bharti S, Golechha M, Bhatia J, Nag TC, Ray R, Arava S and Arya DS. (2015): Febuxostat ameliorates doxorubicin-induced cardiotoxicity in rats. Chem Biol Interact. Jul 25;237:96-103. doi: 10.1016/j.cbi.2015.05.013. Epub May 30.
- [11] Kim YH, Park SM, Kim M, Kim SH, Lim SY, Ahn JC, Song WH and Shim WJ. (2012):Cardioprotective effects of rosuvastatin and carvedilol on delayed cardiotoxicity of doxorubicin in rats. Toxicol Mech Methods. Jul; 22(6):488-98. doi: 10.3109/15376516.2012.678406. Epub 2012 Apr 19.
- [12] Arica V, Demir İH, Tutanc M, Basarslan F, Arica S, Karcoıglu M, Öztürk H and Nacar A. (2013):Nacetylcysteine prevents doxorubucine-induced cardiotoxicity in rats. Hum Exp Toxicol. Jun;32(6):655-61. doi: 10.1177/0960327112467043. Epub 2013 Feb 19.
- [13] Halliwell B and Chirico S. (1993): Lipid peroxidation: its mechanism, measurement, and significance. Am J Clin Nutr; 57: 715-724.
- [14] Bergemeyer H, Gawehn K and Grassl M. (1974): Methods of Enzymatic Analysis. Volume I, 2nd ed., Academic Press, Inc.,New York.P:515-516.



- [15] *Bodor G (1994):* Cardiac troponin-I: a highly specific biochemical marker for myocardial infarction. J. Clin. Immunoassay .17: 40 45.
- [16] Klinik M, Muller AM and Rose-John S. (1998): Interlukin-6 and soluble interlukine -6 receptor: direct stimulation of gp130 and hemopoiesis. Blood, 15[29]:3495-3504.
- [17] Drury, RAB and Wallington EA. (1967): Carlton's Histological technique, 4th ed. Oxford University Press, Oxford, P. 129.
- [18] Livak KJ and Schmittgen TD. (2001): "Analysis of relative gene expression data using real-time quantitiative PCR and the $2-\Delta\Delta$ CT method," Methods, vol. 25, no. 4, pp. 402 408.
- [19] Goldstone, LA (1983): Understanding medical statistics. William Heinmann Medical Books Limited, London. (2): 50-52.
- [20] *Alberto DI, Roberto D, Daniela C, Maria T and Mauro P. (2008):* Biochemical Markers for prediction of chemotherpay-induced Cardiotoxicity. Am J Clin Pathol; 130: 688 695.
- [21] Wang XY, Yang CT, Zheng DD, Mo LQ, Lan AP, Yang ZL, Hu F, Chen PX, Liao XX and Feng JQ. (2012): Hydrogen sulfide protects H9c2 cells against doxorubicin-induced cardiotoxicity through inhibition of endoplasmic reticulum stress. Mol Cell Biochem. Apr;363(1-2):419-26. doi: 10.1007/s11010-011-1194-6. Epub 2011 Dec 28.
- [22] Yang Y, Zhao L, An R, Yang X and Liu H. (2015). Melatonin alleviates brain injury in mice subjected to cecal ligation and puncture via attenuating inflammation, apoptosis, and oxidative stress: the role of Sirt1 signaling. J. Pineal. Res. 59, 230–239. 10.1111/jpi.12254
- [23] Li YG, Zhu W, Tao JP, Xin P, Liu MY, Li JB and Wei M. (2013): Resveratrol protects cardiomyocytes from oxidative stress through SIRT1 and mitochondrial biogenesis signaling pathways. Biochem Biophys Res Commun. 2013;438:270–276. doi: 10.1016/j.bbrc.2013.07.042. [PubMed] [CrossRef] [Google Scholar]
- [24] Maryam R, Majid M, Rohollah B, Shahram E, Seyed M. And Ahmed R. (2010): The modulatory effect of lithium on doxorubicin induced cardiotoxicity in rat. European Journal of pharmacology volume 641, Issues 2-3, 1 September, Pages 193 – 198.
- [25] *Kilickap S, Akgul E, Aksoy S, Aytemir K. And Barista I. (2005):* Doxorubicin-induced second degree and complete arioventricular block. Europace; 7 (3): 227 230.
- [26] Zhou R, Xu Q, Zheng P, Yan L, Zheng J. And Dai G. (2008): Cardioproective effect of fluvastain on isoproterenol-induced myocardial infarction in rat. European Journal of Pharmacology; 586 (1): 244-250.
- [27] Rashikh A, Najmi AK, Akhtar M, Mahmood D, Pillai KK and Ahamed SJ. (2011): Protective effects of aliskiren in doxorubicin-induced acute cardiomyopathy in rats. Human & experimental toxicology; 30 (2): 102 – 109.
- [28] Hadi N, Yousif NG, Al-Amran FG, Huntei NK, Mohammad BI and Ali SJ. (2012): Vitamin E and telmisartan atenuates doxorubicin induced cardiac injury in rat through down regulation of inflammatory response. BMC. Cardiovascular disorders; 12 (1): 1.
- [29] Shao J, Nagaku M, Inagi R, Kato H, Miyata T, Matsusaka T, Noir E. And Eujita T. (2007): Receptorindependent intracellular radical scavenging activity of an angiotensin II receptor blocker. Journal of hypertension, 25(8): 1643 – 1649,
- [30] Danz EDB, Skramsted J, Henry N, Bennett JA and Keller RS. (2009): Resveratrol prevents doxorubicin cardiotoxicity through mitochondrial stabilization and the Sirt 1 pahway. Free radical Biology and Medicine; 46 (12); 1589 1597.
- [31] Zordoky BN, Anwar-Mohamed A, Aboutable ME, El-Kadi AO. (2010): Acute doxorubicin cardiotoxicity alters cardiac cytochrome P. 450.
- [32] Spallarossa P, Garibaldi S, Altieri P, Fabbi P, Manca V, Nasti S, Rossettin P, Ghigliotti G, Ballestrero A, Patrone F, Barsotti A and Brunelli C. (2004): Carvedilol prevents doxorubicin-induced free radical release and apoptosis in cardiomyocytes in vitro. J Mol Cell Cardiol. Oct;37(4):837-46.
- [33] Oliveira PJ1, Bjork JA, Santos MS, Leino RL, Froberg MK, Moreno AJ and Wallace KB. (2004): Carvedilolmediated antioxidant protection against doxorubicin-induced cardiac mitochondrial toxicity. Toxicol Appl Pharmacol. Oct 15; 200 (2):159-68.
- [34] Mousa HSE, Abdel Aal SM and Abbas NAT. (2018): Umbilical cord blood-mesenchymal stem cells and carvedilol reduce doxorubicin- induced cardiotoxicity: Possible role of insulin-like growth factor-1. Biomed Pharmacother. Sep;105:1192-1204. doi: 10.1016/j.biopha.2018.06.051. Epub Jun 21.
- [35] Zhang QL, Yang JJ and Zhang HS. (2019): Carvedilol (CAR) combined with carnosic acid (CAA) attenuates doxorubicin-induced cardiotoxicity by suppressing excessive oxidative stress, inflammation, apoptosis and autophagy. Biomed Pharmacother. Jan;109:71-83. doi: 10.1016/j.biopha.2018.07.037. Epub 2018 Nov 2.



- [36] Goyal V, Bews H, Cheung D, Premecz S, Mandal S, Shaikh B, Best R, Bhindi R, Chaudhary R, Ravandi A, Thliveris J, Singal PK, Niraula S and Jassal DS. (2016): The Cardioprotective role of N-Acetyl Cysteine amide in the prevention of Doxorubicin and Trastuzumab-mediated Cardiac Dysfunction. Can J Cardiol. Jun 20 pii:S082X (16)30145-3. Doi:10.1016/j.cjca.2016.06.002. [Epub ahead of print].
- [37] Yoshida M, Shiojima I, Ikeda H and Komuro I. (2009): Chronic doxorubicin cardiotoxicity is mediated by oxidative DNA damage-ATM-p53-apoptosis pathway and attenuated by pitavastatin through the inhibition of Rac1 activity. J Mol Cell Cardiol. Nov;47(5):698-705. doi: 10.1016/j.yjmcc.2009.07.024. Epub 2009 Aug 3.
- [38] Mansour HH, El Kiki SM and Hasan HF. (2015): Protective effect of N-acetylcysteine on cyclophosphamide-induced cardiotoxicity in rats. Environ Toxicol Pharmacol. Sep;40 (2):417-22. doi: 10.1016/j.etap.2015.07.013. Epub Jul 21.
- [39] Zhao X, Jin Y, Yang L, Hou Z, Liu Y, Sun T, Pei J, Li J, Yao C, Wang X and Chen G⁵ (2018): Promotion of SIRT1 protein degradation and lower SIRT1 gene expression via reactive oxygen species is involved in Sb-induced apoptosis in BEAS-2b cells. Toxicol Lett. Oct 15;296:73-81. doi: 10.1016/j.toxlet.2018.07.047. Epub 2018 Jul 25.
- [40] Yang L, Duan Z, Liu X and Yuan Y (2018): N-acetyl-I-cysteine ameliorates the PM2.5-induced oxidative stress by regulating SIRT-1 in rats. Environ Toxicol Pharmacol. Jan;57:70-75. doi: 10.1016/j.etap.2017.11.011. Epub 2017 Nov 20.